

LUXMI BAI INSTITUTE OF DENTAL SCIENCES AND HOSPITAL, PATIALA
DEPARTMENT OF PROSTHODONTICS CROWN & BRIDGE AND ORAL
IMPLANTOLOGY

OPD NO. :2S26-24551

Age/sex : 36/M

Chief Complaint: Patient complains of difficulty in chewing, fluid leakage into nose and hypernasal speech resulting from opening between oral and nasal cavities

Date: 09/09/2026

Pre-operative:



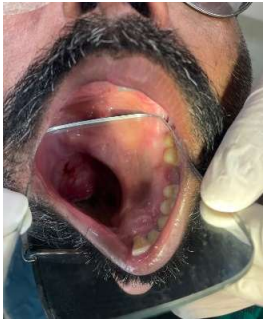

Procedure done : Fabrication of removable maxillary bulb obturator.

Lab procedures:



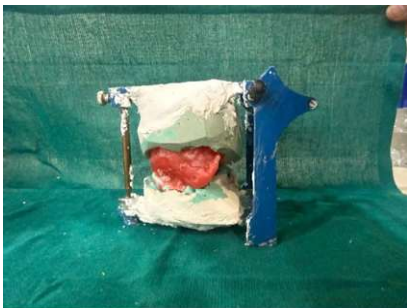

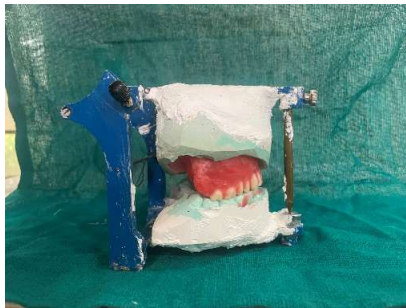

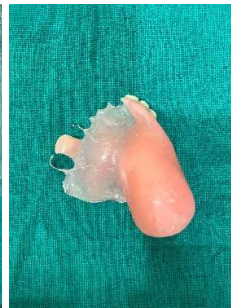

Post operative:



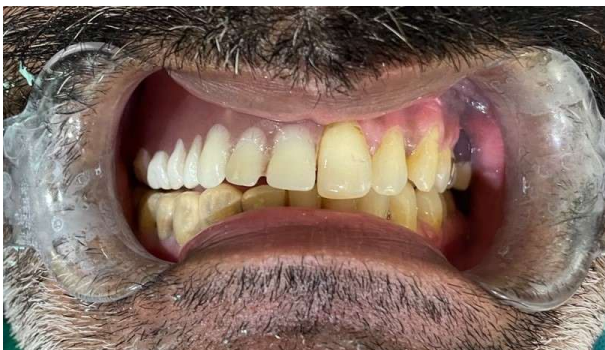

LUXMI BAI INSTITUTE OF DENTAL SCIENCES AND HOSPITAL, PATIALA
DEPARTMENT OF PROSTHODONTICS CROWN & BRIDGE AND ORAL
IMPLANTOLOGY

OPD NO.: 2S26-25158

Age/Sex: 55/M

Chief Complaint: Patient complaints of loose previous denture. **Date:** 28/09/2026

Investigation : Maxillary anterior alveolar ridge is flabby.

Pre-operative Pictures:



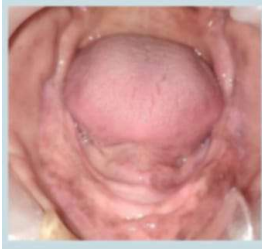

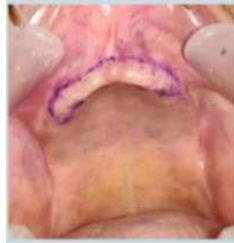

Procedure done: Fabrication of complete denture.



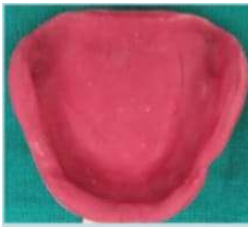

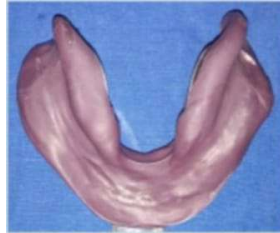

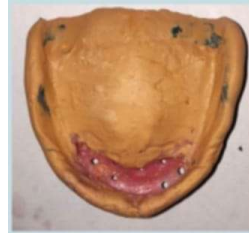

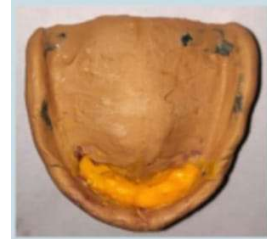

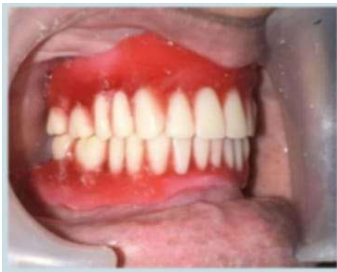

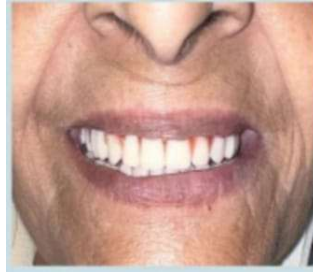

Post operative:



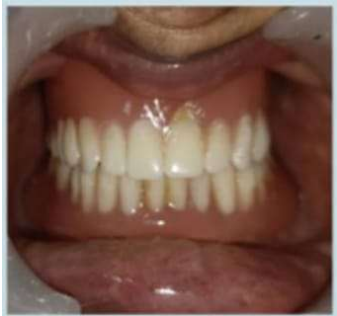

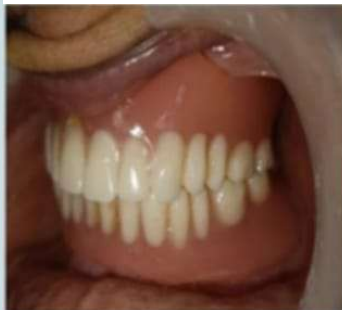

LUXMI BAI INSTITUTE OF DENTAL SCIENCES AND HOSPITAL, PATIALA
DEPARTMENT OF PROSTHODONTICS CROWN & BRIDGE AND ORAL
IMPLANTOLOGY

OPD No. : 2JU2614393

Age/Sex : 38/F

Date : 17/07/2026

Chief Complaint: Patient complains of an opening in the upper posterior region with passage of fluids/food between the oral cavity and nose.

Diagnosis: Oro-Nasal Fistula involving the maxillary posterior region.

Procedure Done : Closure of oro nasal fistula with removable partial denture.



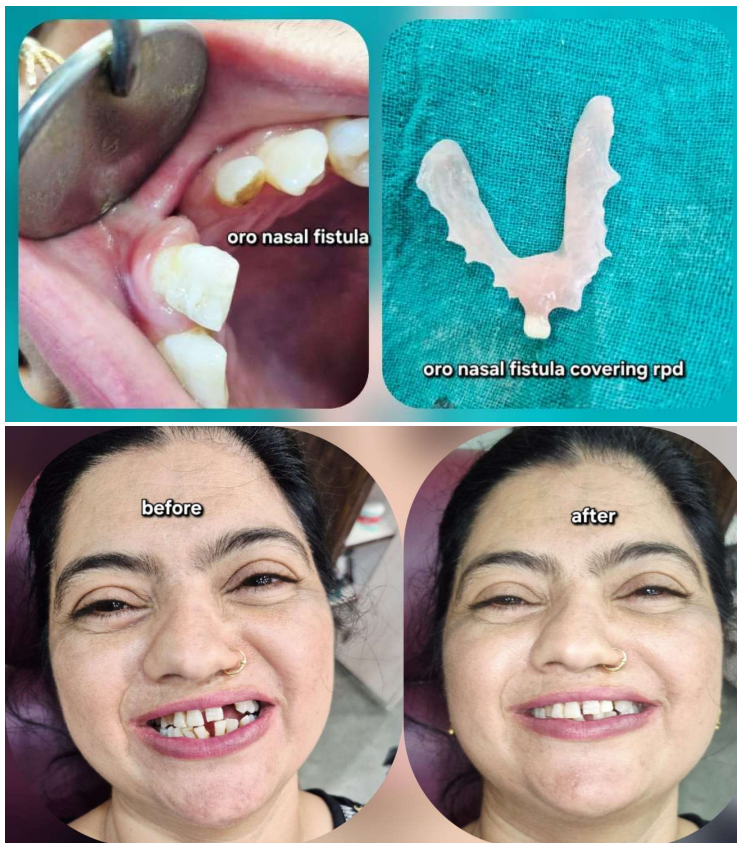

LUXMI BAI INSTITUTE OF DENTAL SCIENCES AND HOSPITAL, PATIALA
DEPARTMENT OF PROSTHODONTICS CROWN & BRIDGE AND ORAL
IMPLANTOLOGY

OPD No. : 2F26-51556

Age/Sex : 71/M

Date : 03/02/2026

Chief Complaint: Patient complaints of difficulty in chewing food due to communication between mouth and nasal cavity.

Diagnosis: Oro-Nasal Fistula involving the maxillary anterior region.

Procedure Done : Closure of oro-nasal fistula with removable partial denture.



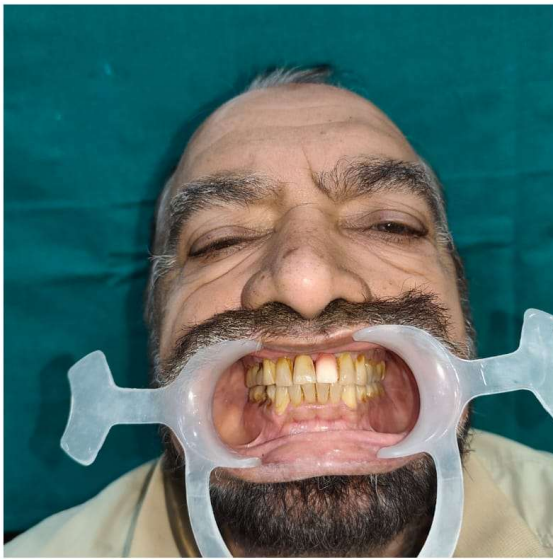

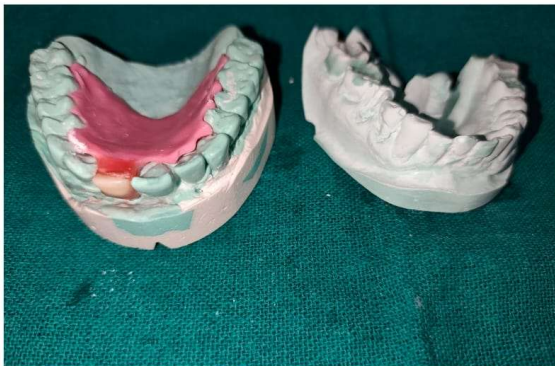

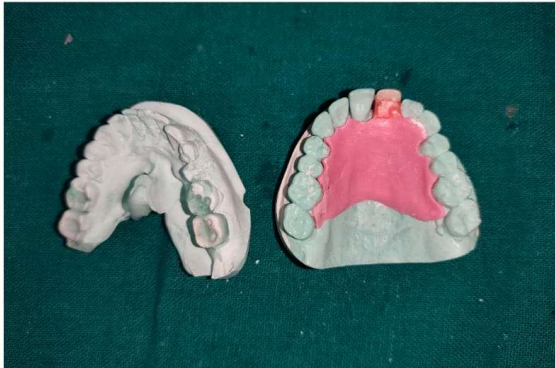

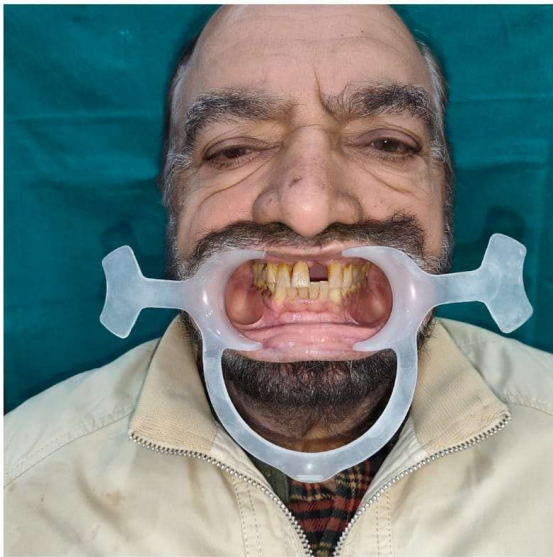

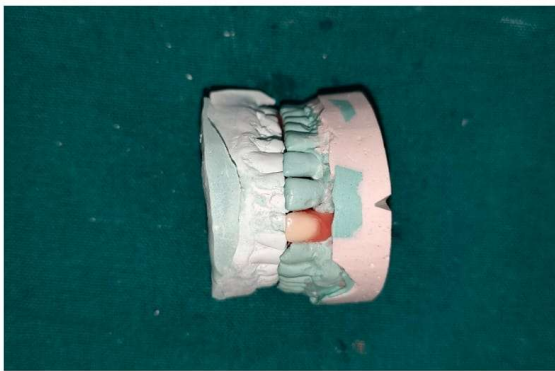

LUXMI BAI INSTITUTE OF DENTAL SCIENCES AND HOSPITAL, PATIALA
DEPARTMENT OF PROSTHODONTICS CROWN & BRIDGE AND ORAL
IMPLANTOLOGY

OPD No. : 2M26-04898

Age/Sex : 65/F

Date :13/05/2026

Chief Complaint: Patient complaints of difficulty in chewing and discomfort while speaking.

Diagnosis: severally resorbed lower mandibular ridge.

Procedure Done : Neutral zone impression technique.

Pre-operative pictures



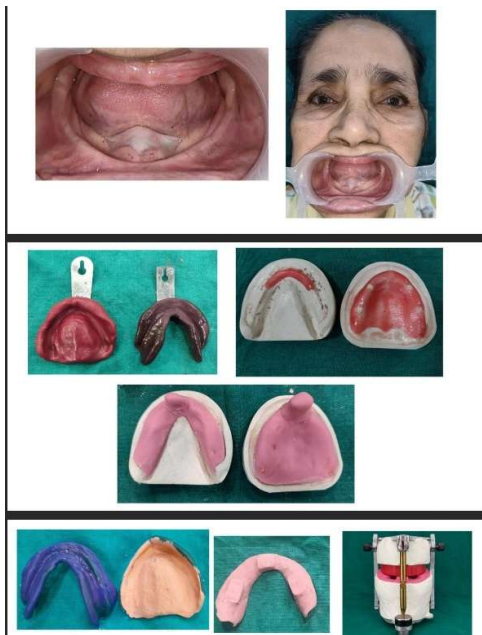

Lab procedure and Post-Operative pictures

