CASES FOR THE DEPARTMENT OF ORAL MEDICINE AND RADIOLOGY



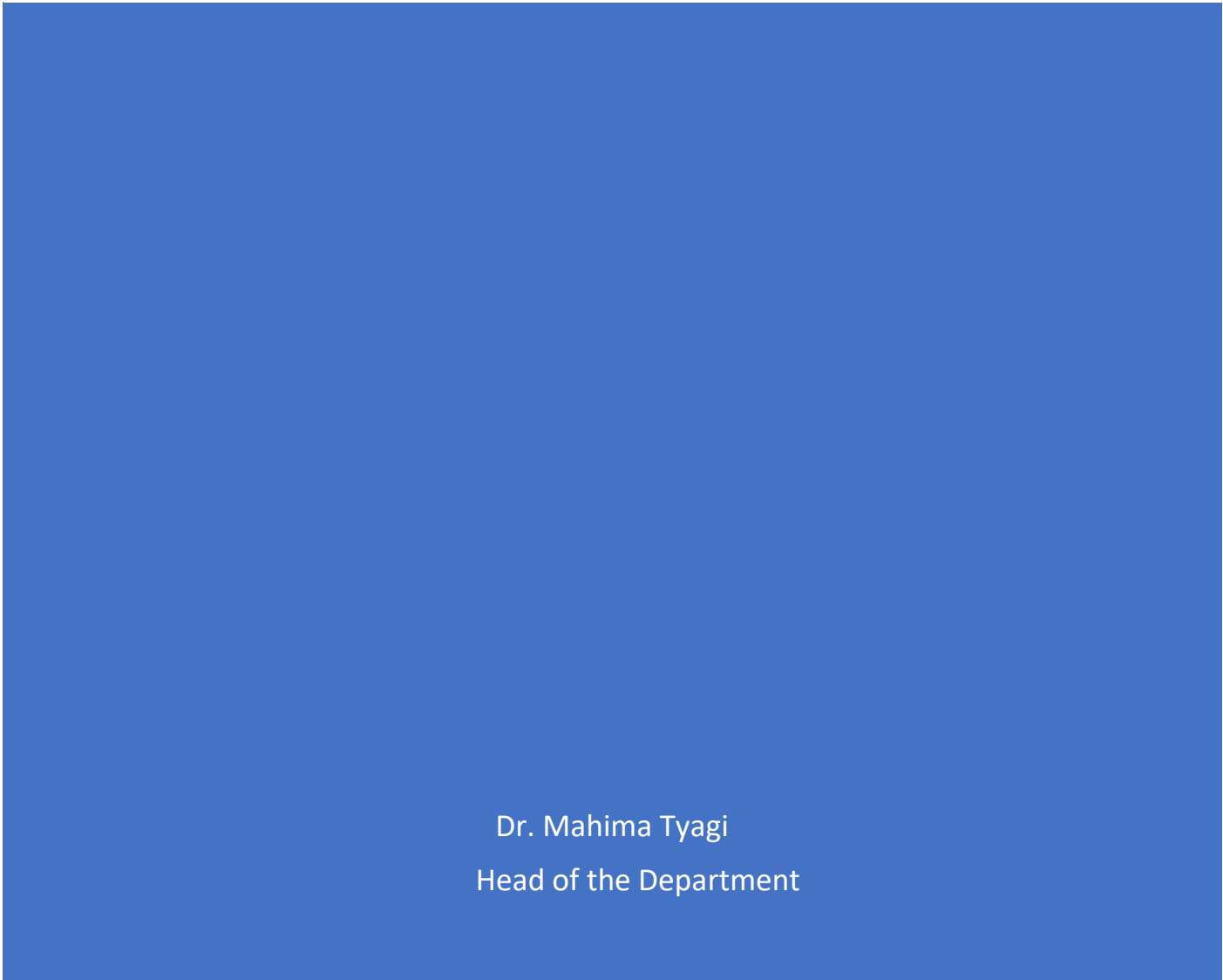

Dr. Mahima Tyagi
Head of the Department

FOR THE
MONTH OF
AUGUST 2026

CASE-1



Name: Kuldeep Singh

Age: 50/M

**Patients wants
removal of teeth in
upper left back tooth
region.**



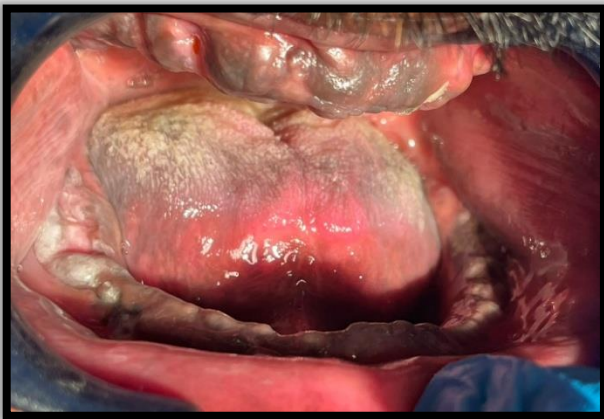

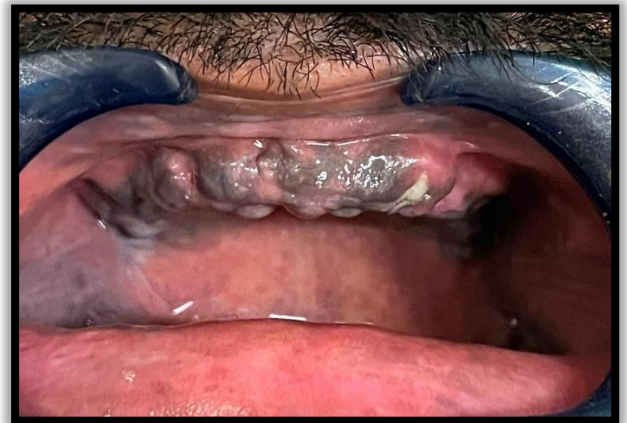

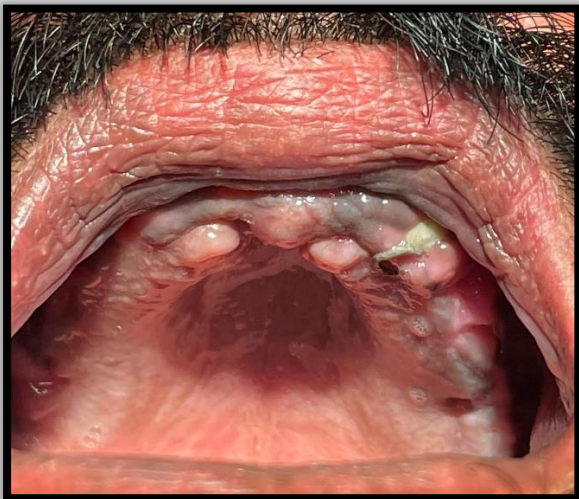

Provisional Diagnosis:

- Smokers Palate
- Fissured Tongue

And patient was referred to
PHD department for Tobacco
counselling.

CASE-2



Name: Palwinder Singh

Age: 42/M

Patient complains of gap in upper front tooth region and wants to get it filled.



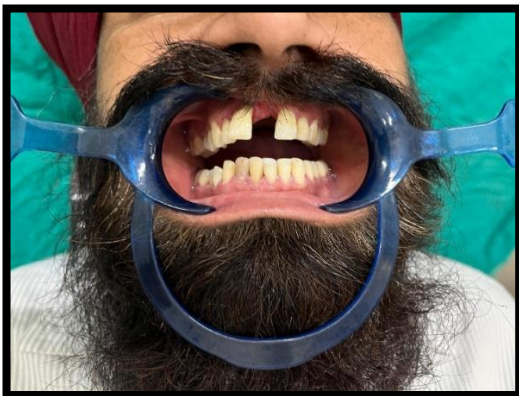

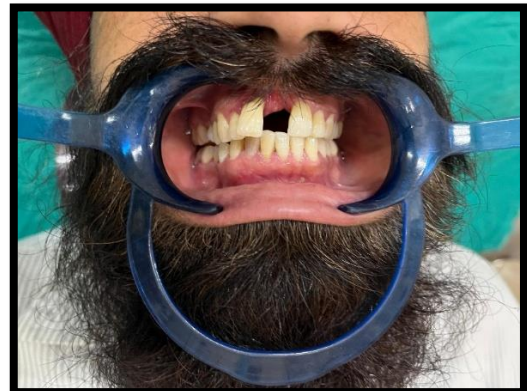

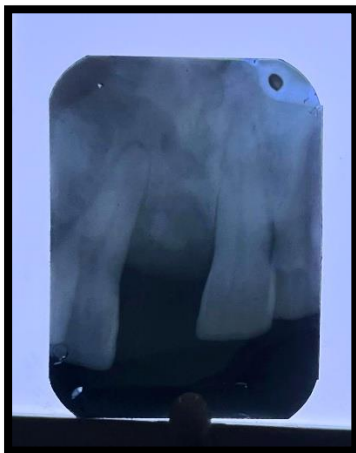

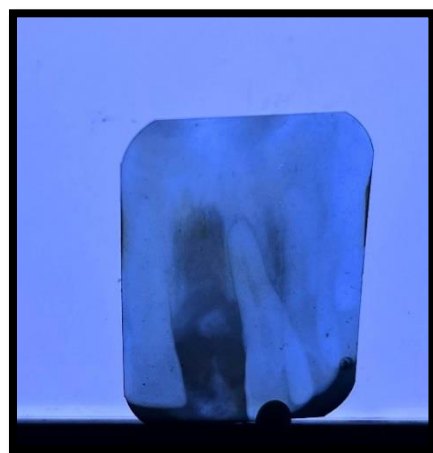

The patient's cytology report indicated a diagnosis of Oral Submucous Fibrosis (OSMF). However, on evaluation of the previous radiograph, the patient was diagnosed with Peripheral Ossifying Fibroma (POF).

CASE-3



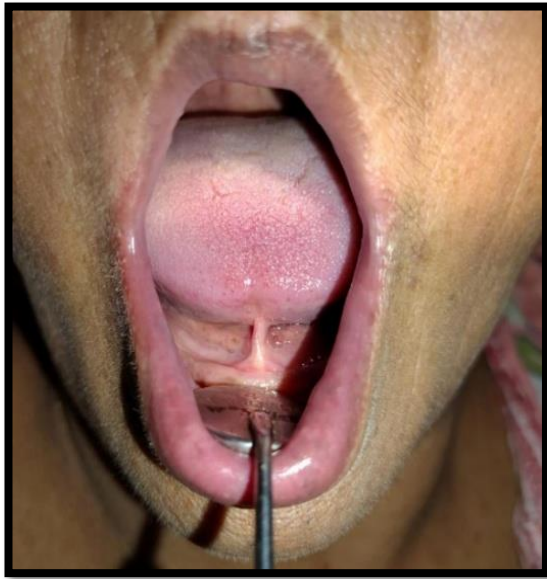

Name: Geeta Age: 66/F

Patient wants replacement of missing natural teeth and also complains of burning sensation on the right cheek region from past 3-4 months. Patient has a history of hypertension and has been on regular antihypertensive medication (Ramipril-5mg) for past 3-4 years.



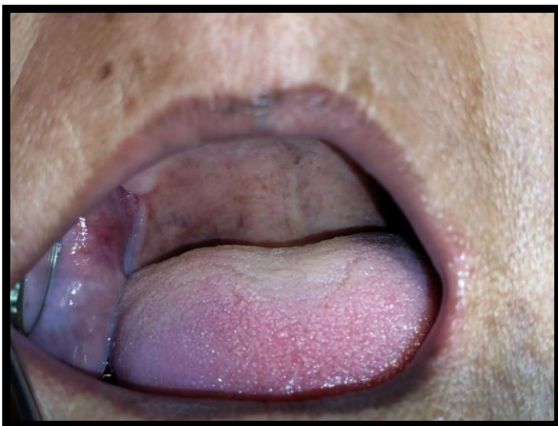

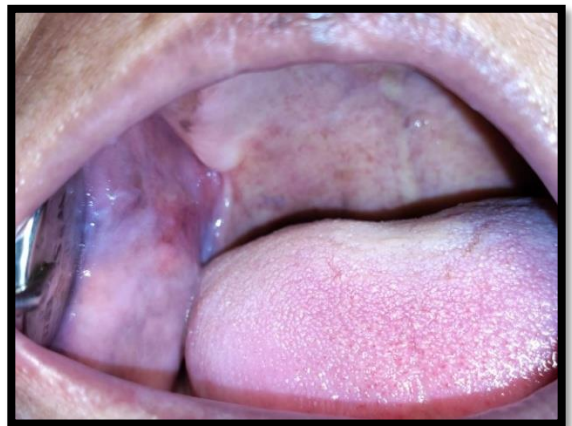

Provisional Diagnosis:

- **Lichenoid Reaction**
- **Tongue Tie**

CASE-4

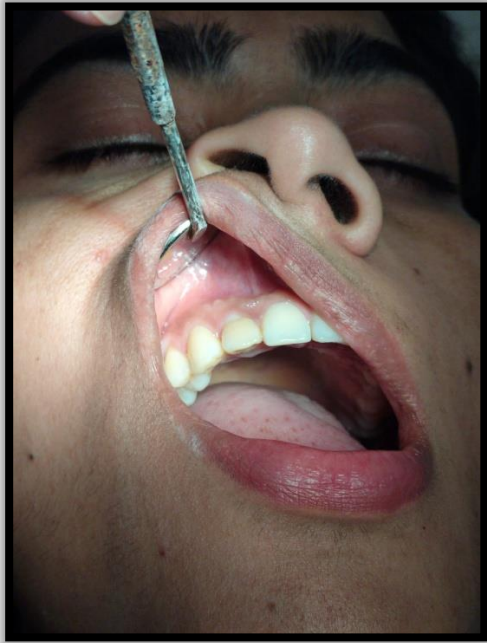

Name: Rupinder Kaur

Age: 32/F

Patient complains in the anterior palate

Patient gives history of fracture to upper front teeth during childhood.



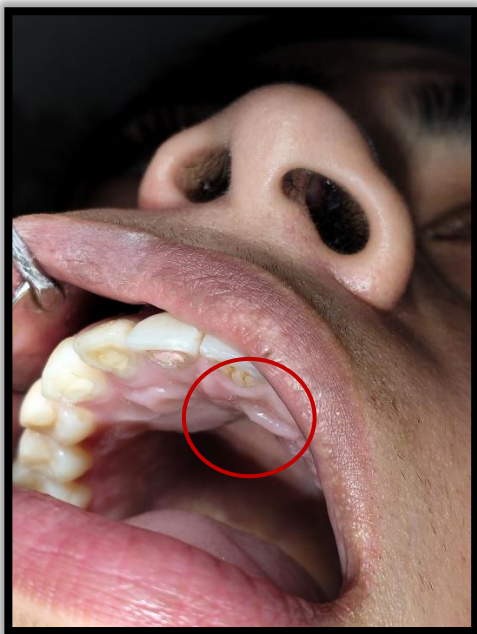

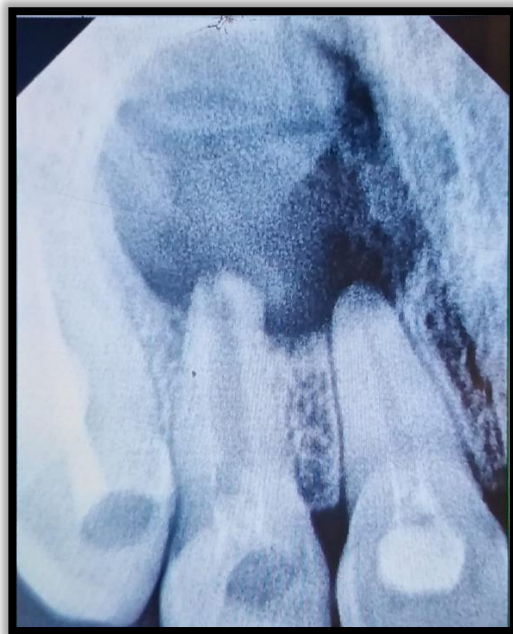

Provisional Diagnosis:

Periapical cyst w.r.t. 11 &
21

CASE- 5



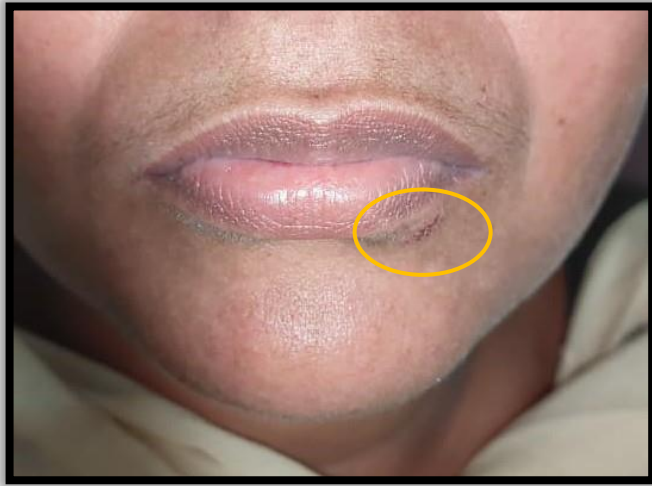

Name: Pardeep Kaur

Age: 38/F

Patient complained of dryness in mouth



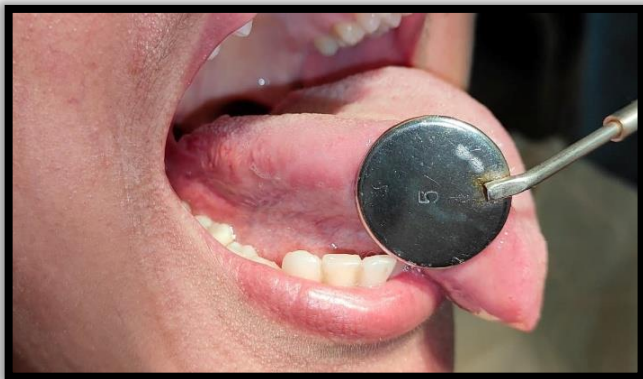

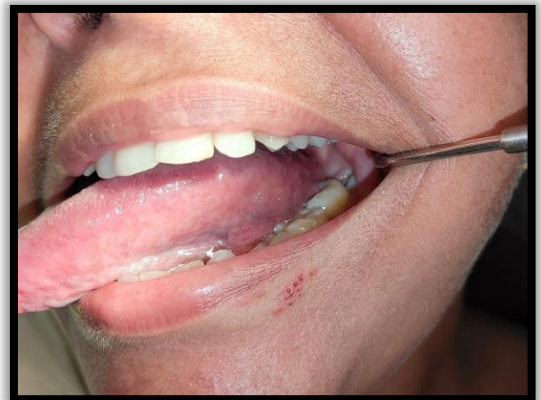

Provisional Diagnosis:

Sjogren Syndrome

CASE -6



Name: Inderjit Kaur

Age: 45/F

Patient complained of pain in lower left back tooth region.



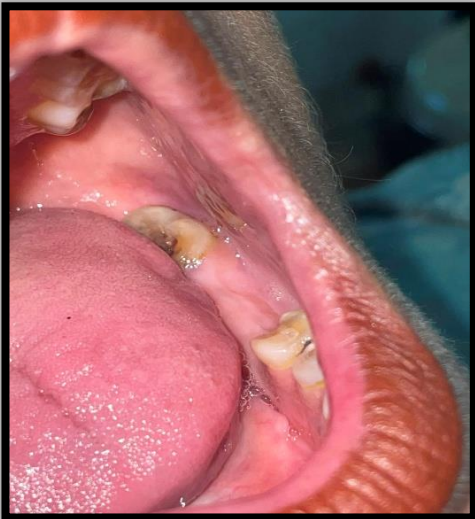

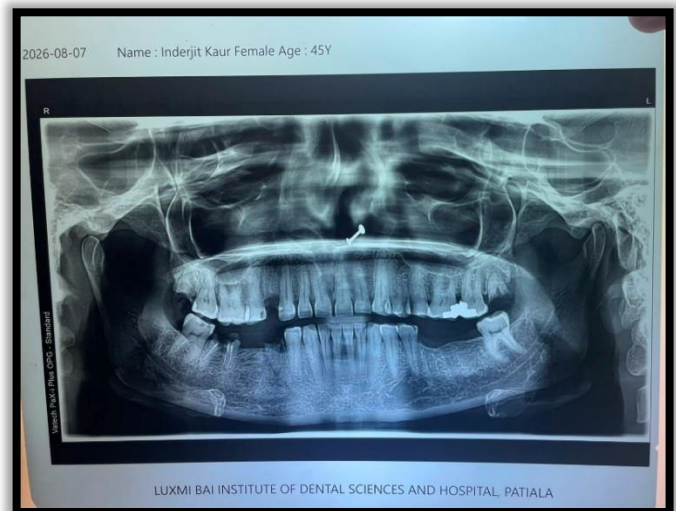

Incidental Finding:

On clinical examination along with OPG evaluation, the patient was diagnosed with an early stage of PCOD.

CASES FOR THE

MONTH OF

SEPTEMBER

2026

CASE-1



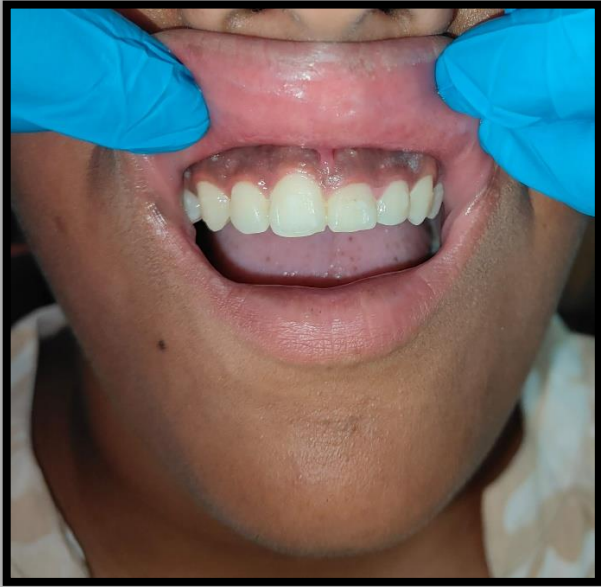

Name: Arshpreet
Kaur

Age: 18/F

Patient complained of
pain in upper front
anterior tooth region.



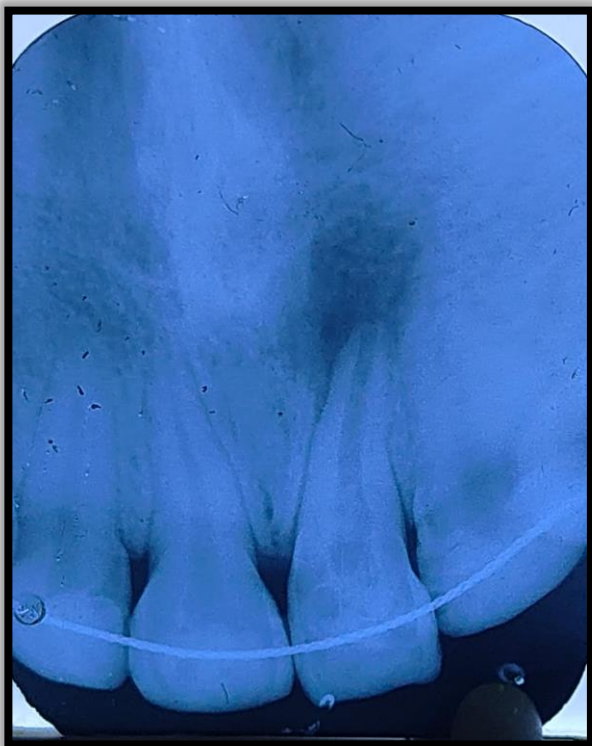

Provisional
Diagnosis:
Periapical
Abscess w.r.t 21

CASE-2

Name: Mohd. Aayman

Age: 23/M

Patient complains of pain in upper left back tooth region



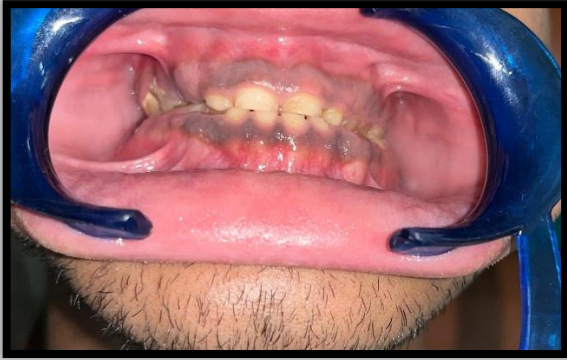

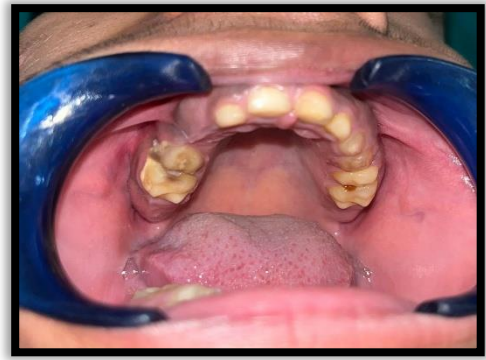

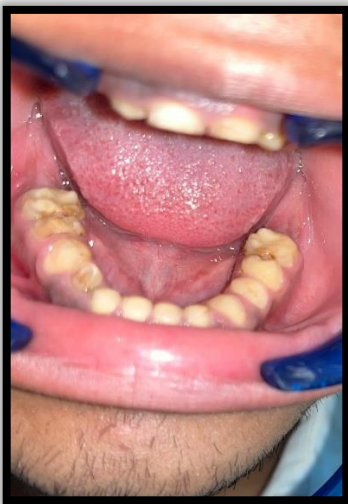

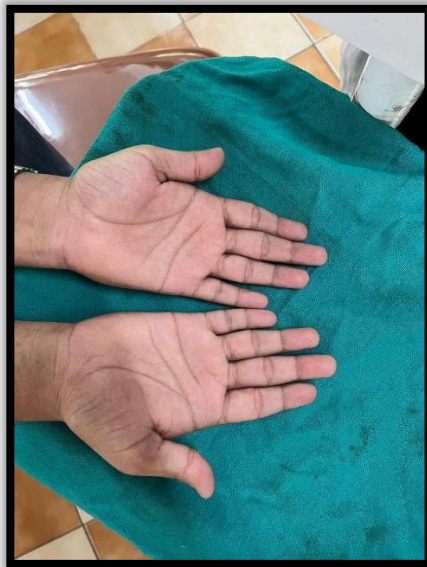

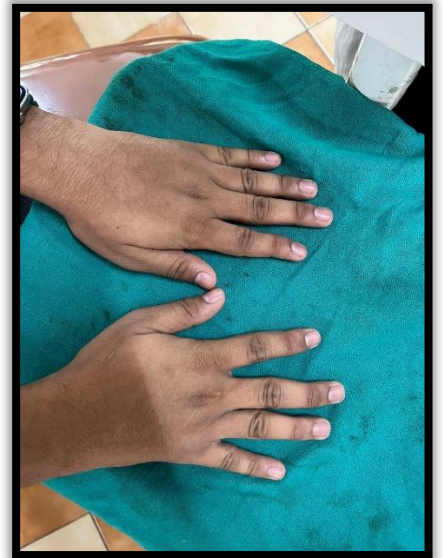

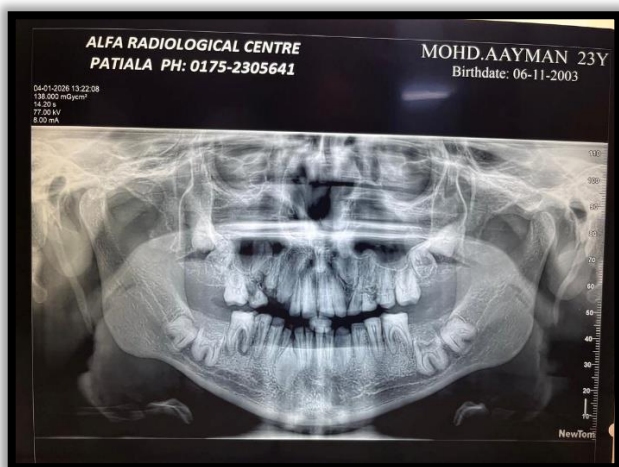

Provisional Diagnosis:

- Amelogenesis Imperfecta
- Non-Syndromic Multiple Tooth Impaction

CASE- 3



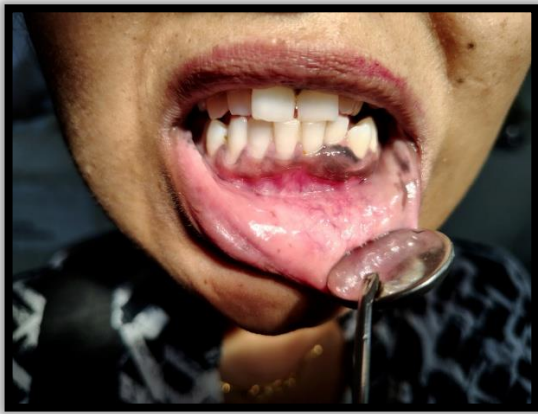

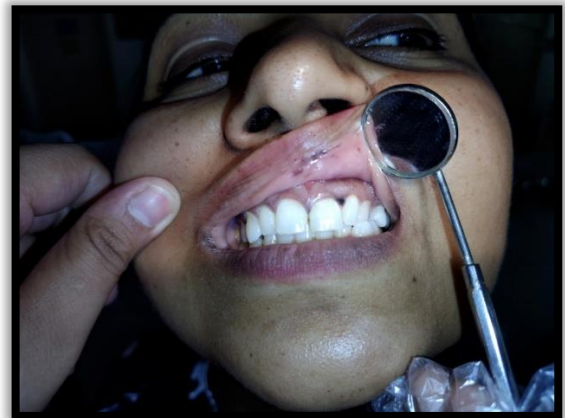

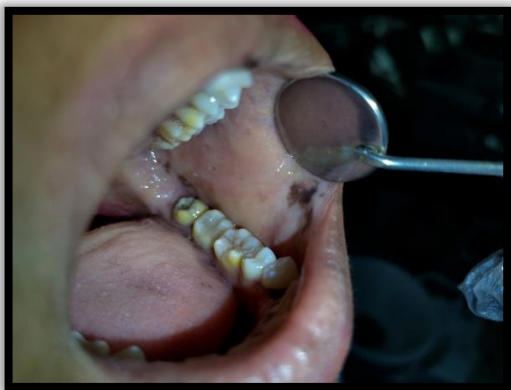

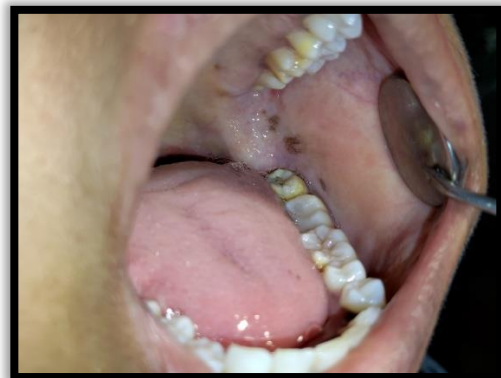

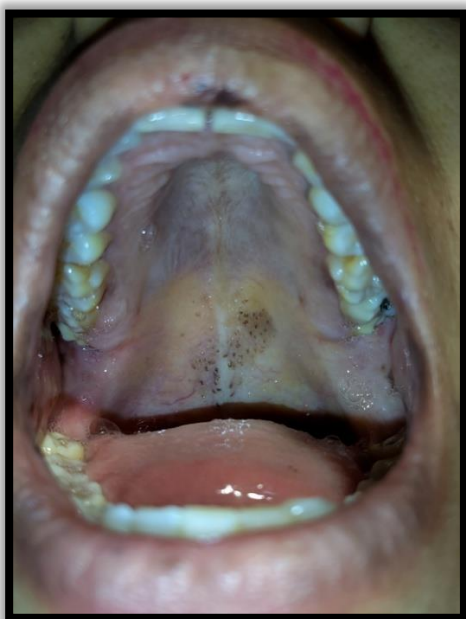

Provisional
Diagnosis:
Melanoma?

CASE- 4



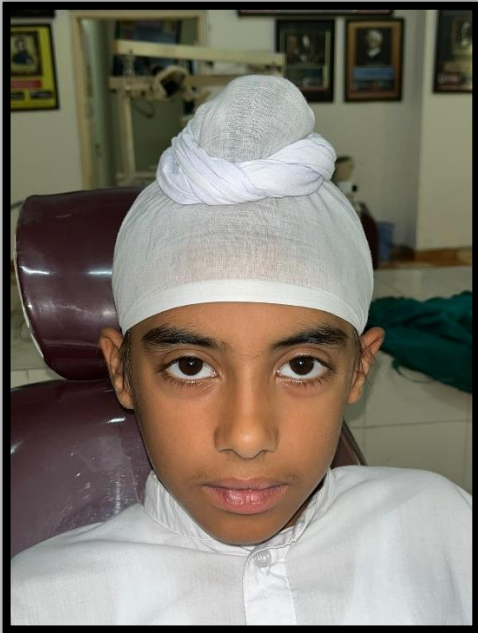

Name: Jaskirat S.

Age: 11/M

Patient complains of
pain in lower left
back tooth region.



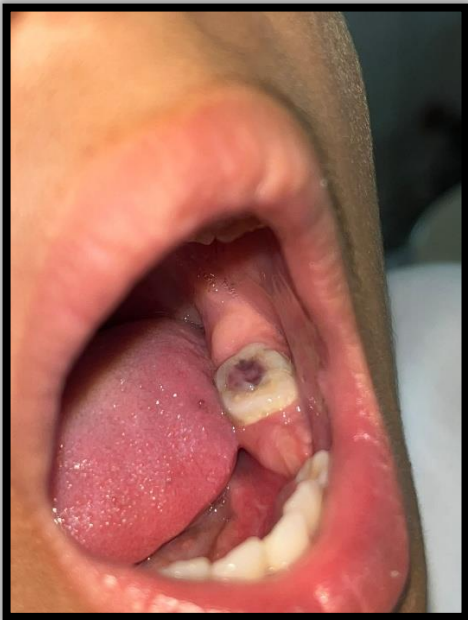

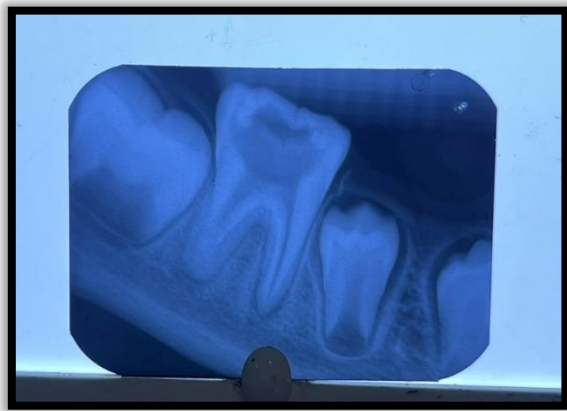

Provisional Diagnosis:

Pulp Hyperplasia

CASE-5



Patient complained
of food lodgement
in upper left back
tooth region



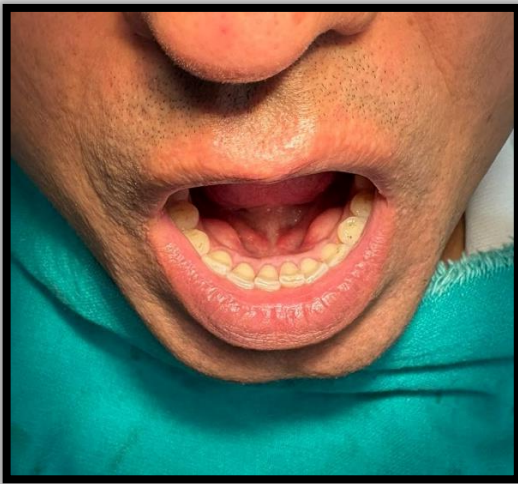

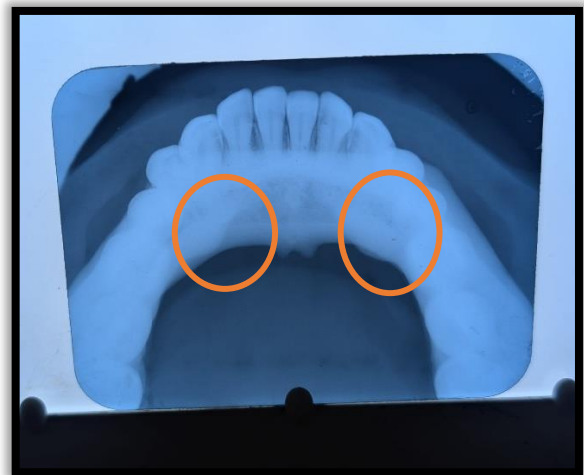

Incidental
Finding:
Mandibular
Tori