

LUXMI BAI INSTITUTE OF DENTAL SCIENCES & HOSPITAL, PATIALA
DEPARTMENT OF PERIODONTOLOGY & ORAL IMPLANTOLOGY

OPD No. : 2D25-46498

Age/Sex: 65/M

Chief Complaint : Patient complains of edentulous space and wants restoration with a fixed prosthesis

Date: 30-9-26

Investigations : Blood investigations, OPG



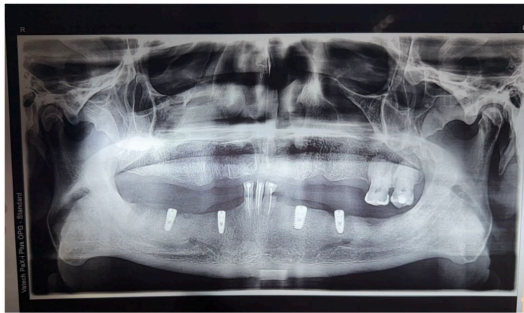

Procedure done : Surgical uncoverage done wrt 34,36 under LA and Healing abutment placed wrt 34,36



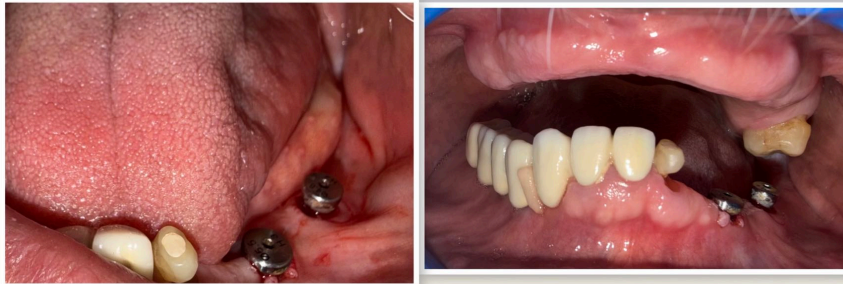

Second stage implant, Surgical uncoverage done wrt 34,36 under LA and Healing abutment placed wrt 34,36

LUXMI BAI INSTITUTE OF DENTAL SCIENCES & HOSPITAL, PATIALA
DEPARTMENT OF PERIODONTOLOGY & ORAL IMPLANTOLOGY

OPD No. : 2S26-26186

Age/Sex:34/M

Chief Complaint : Patient complaints of mobility of upper front tooth.

Date: 18/9/26

Investigations :

Procedure done : Splinting done from canine to canine

Pre-operative photographs

Post-operative photographs



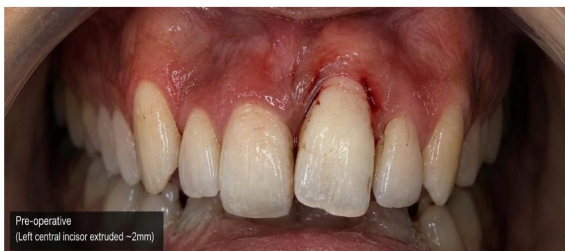

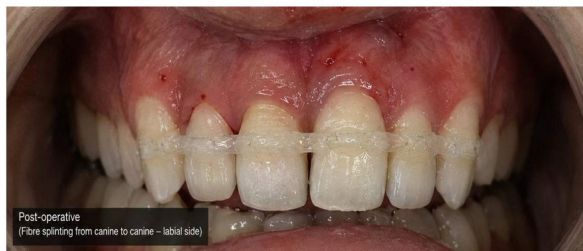

LUXMI BAI INSTITUTE OF DENTAL SCIENCES & HOSPITAL, PATIALA
DEPARTMENT OF PERIODONTOLOGY & ORAL IMPLANTOLOGY

OPD No. :2S26-26278

Age/Sex:60/M

Chief Complaint: Pt. complains of pain in lower right back tooth region since a week

Date:
30/9/2026

Investigations: Routine blood investigations and OPG



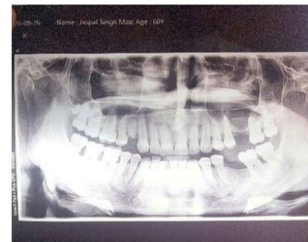

Procedure done : Flap surgery done wrt 43,44,45,46,47 under LA, sutures placed and coe pak placed

Pre-operative photographs



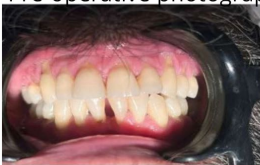

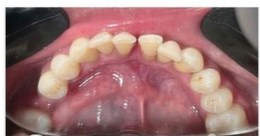

Operative Photographs



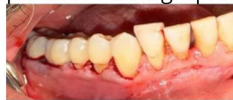

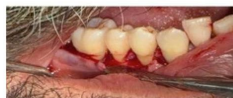

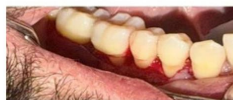

INCISION

Flap Reflection

Debridement

Post-operative photographs



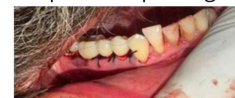

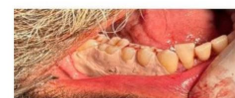

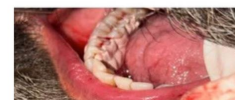

sutures placed

Coe Pak placed

LUXMI BAI INSTITUTE OF DENTAL SCIENCES & HOSPITAL, PATIALA
DEPARTMENT OF PERIODONTOLOGY & ORAL IMPLANTOLOGY

OPD No. : 2S26-26448 **Age / Sex:** 41/M

Chief Complaint : Patient complains of hyperpigmentation in lower anteriors.

Date: 21/9/2026

Investigations : Blood tests

Procedure done : De-pigmentation done wrt lower anteriors using Kirkland knife under LA and COE pack placed.

Pre-operative photographs



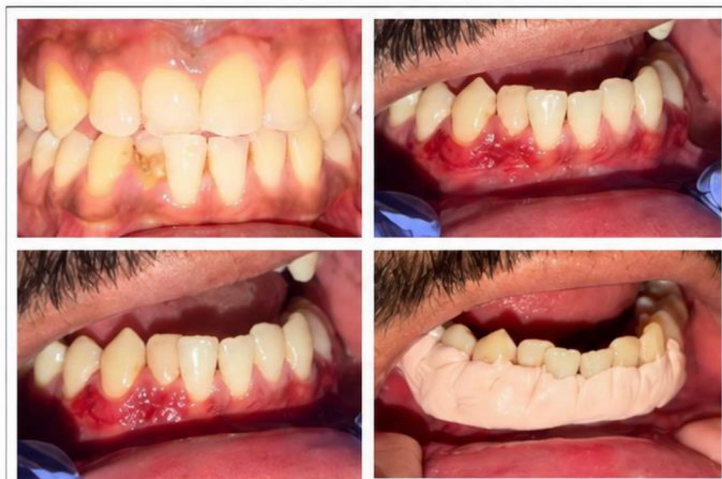

Post-operative photographs

