

# **Luxmi Bai Institute of Dental Sciences and Hospital ,Patiala**

## **Department of conservative dentistry and endodontics**

OPD No.-2S26-24303

Age/Sex-30/M

Chief complaint-Patient complains of pain w.r.t lower right back tooth region since 10-15 days

Procedure-Root canal treatment done followed by composite restoration

### **Radix Entomolaris wrt 46**



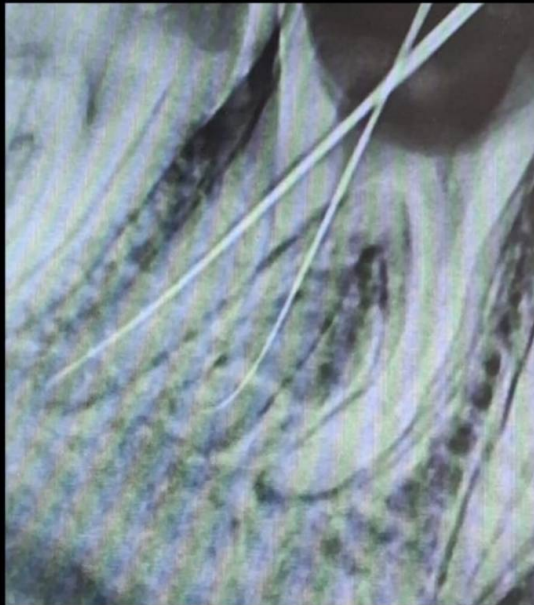

**Pre-op**



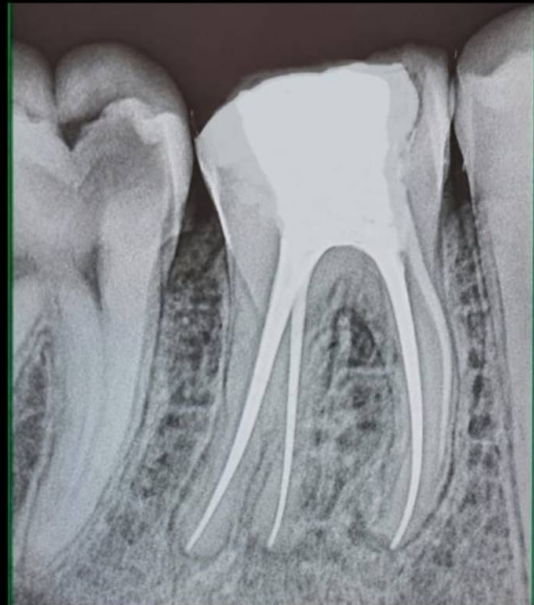

**Post-op**

# Luxmi Bai Institute of Dental Sciences and Hospital

## Department of Conservative Dentistry and Endodontics

OPD No.-2S26-23396

Age/Sex-38/M

Chief complaint- Patient complaints of pain and swelling in the lower left back tooth region

Procedure done-Perforation repair with MTA followed by root canal treatment



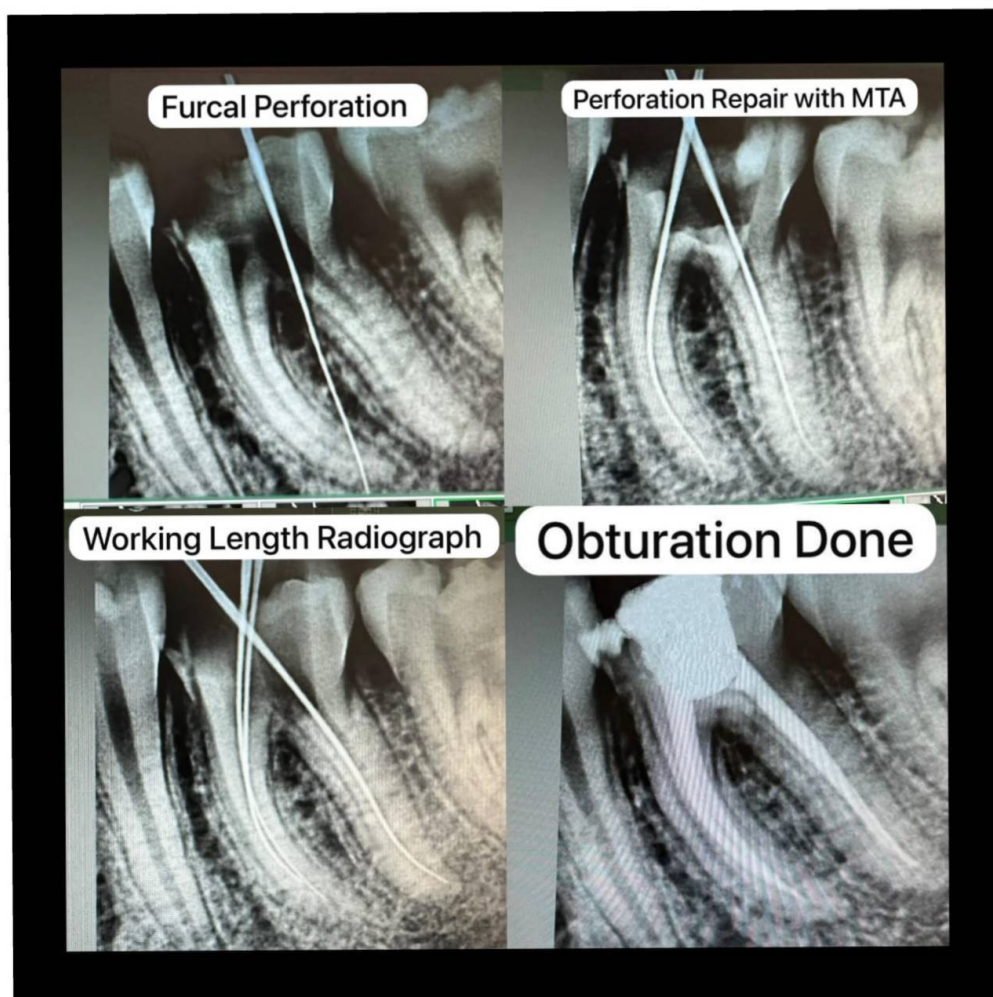

**Luxmi Bai Institute of Dental Sciences and Hospital, Patiala**  
**Department of Conservative Dentistry and Endodontics**

OPD No.-2S26-24617

Age/Sex-27/F

Chief complaint- Patient complains of broken tooth w.r.t upper left front tooth 2-3 days back

Procedure- Composite build-up done w.r.t 21



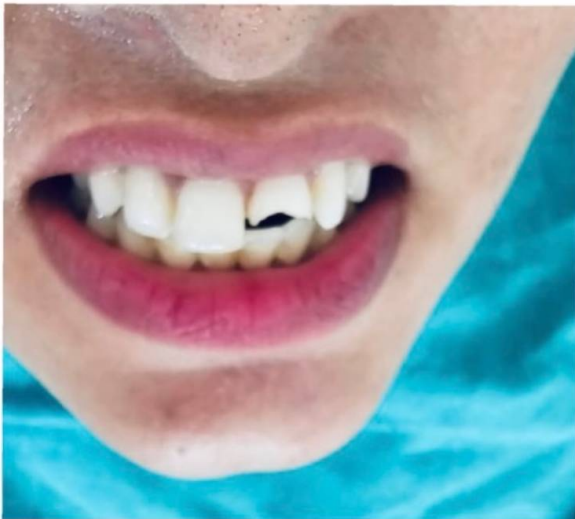

Pre op  
w.r.t 21



Post op  
w.r.t 21