

SPECIAL CASES OF MONTH AUGUST

ORAL AND MAXILLOFACIAL SURGERY

EXODONTIA- 271

MINOR SURGERIES- 185

MAJOR SURGERIES- 03

CASE-1

OPD NO. 2Ju26-18270

Age-32/M

Patient reported to the department of oral and maxillofacial surgery in Luxmi bai institute of dental sciences and hospital with pain in the right lower back tooth region since 15 days.

ON CLINICAL EXAMINATION

On clinical examination right lower 3rd molar was found to be carious which was then planned for surgical extraction.

RADIOGRAPHIC EXAMINATION-

Roots are found to be curved and touching the inferior alveolar canal.

INTRAOPERATIVELY

Flap was raised , bone cutting was done and tooth was luxated and removed. Suturing was done.



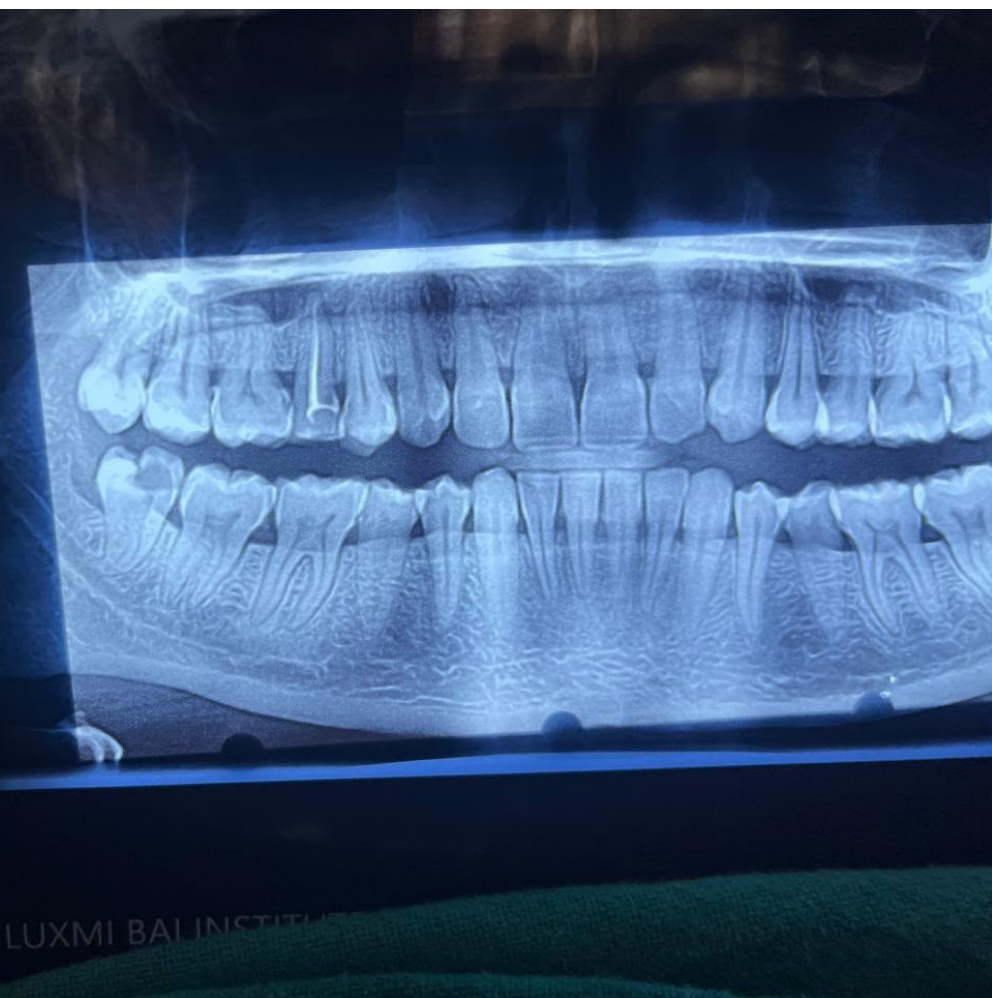

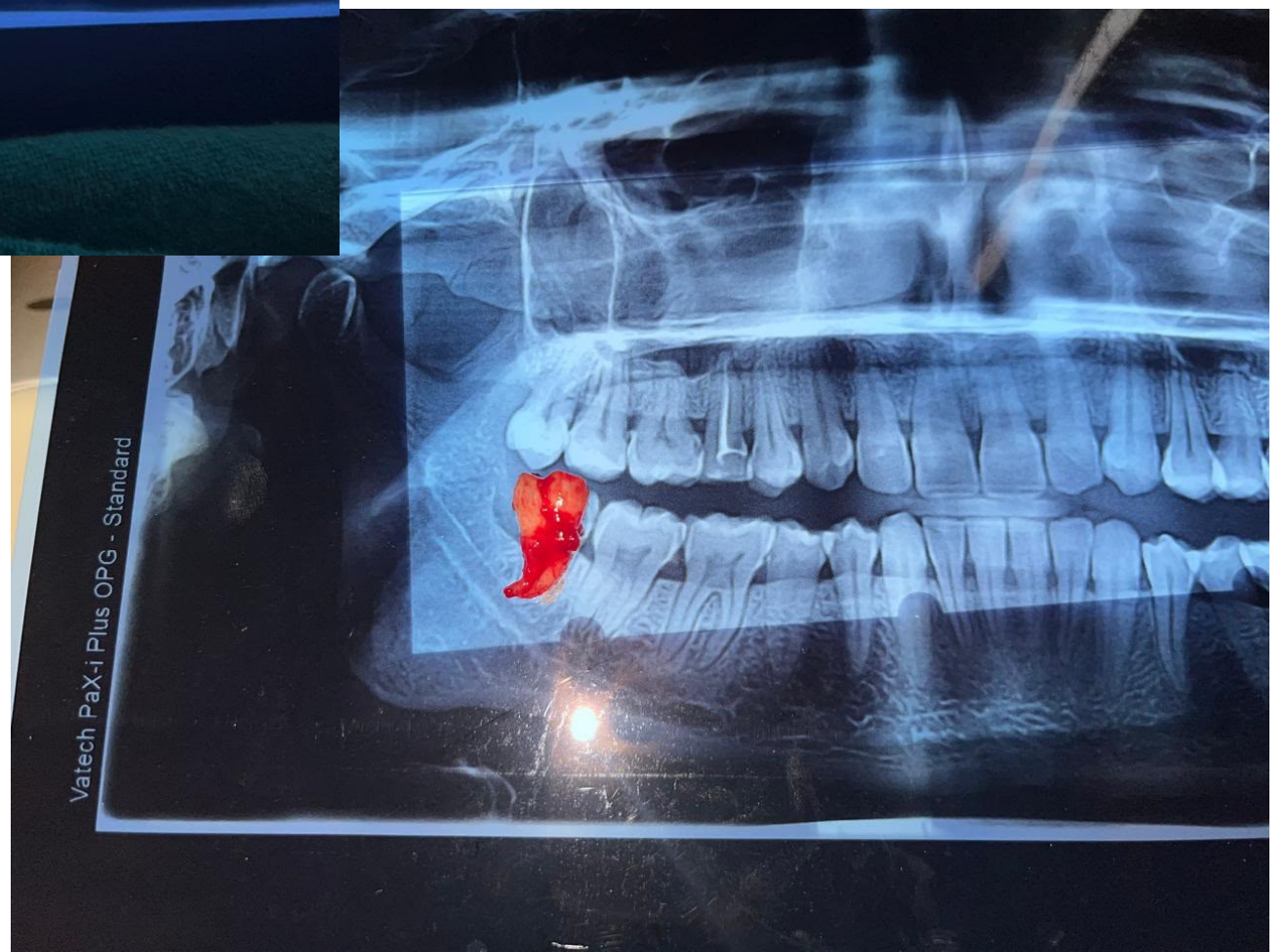

CASE-2

OPD NO. 2A26-18622.

Age-31/F

Patient reported to the department of oral and maxillofacial surgery in Luxmi bai institute of dental sciences and hospital with pain in the right lower back tooth region since 30 days.

ON CLINICAL EXAMINATION

On clinical examination right lower 3rd molar was found to be carious which was then planned for surgical extraction.

RADIOGRAPHIC EXAMINATION-

Roots are found to be thin and touching the inferior alveolar canal.



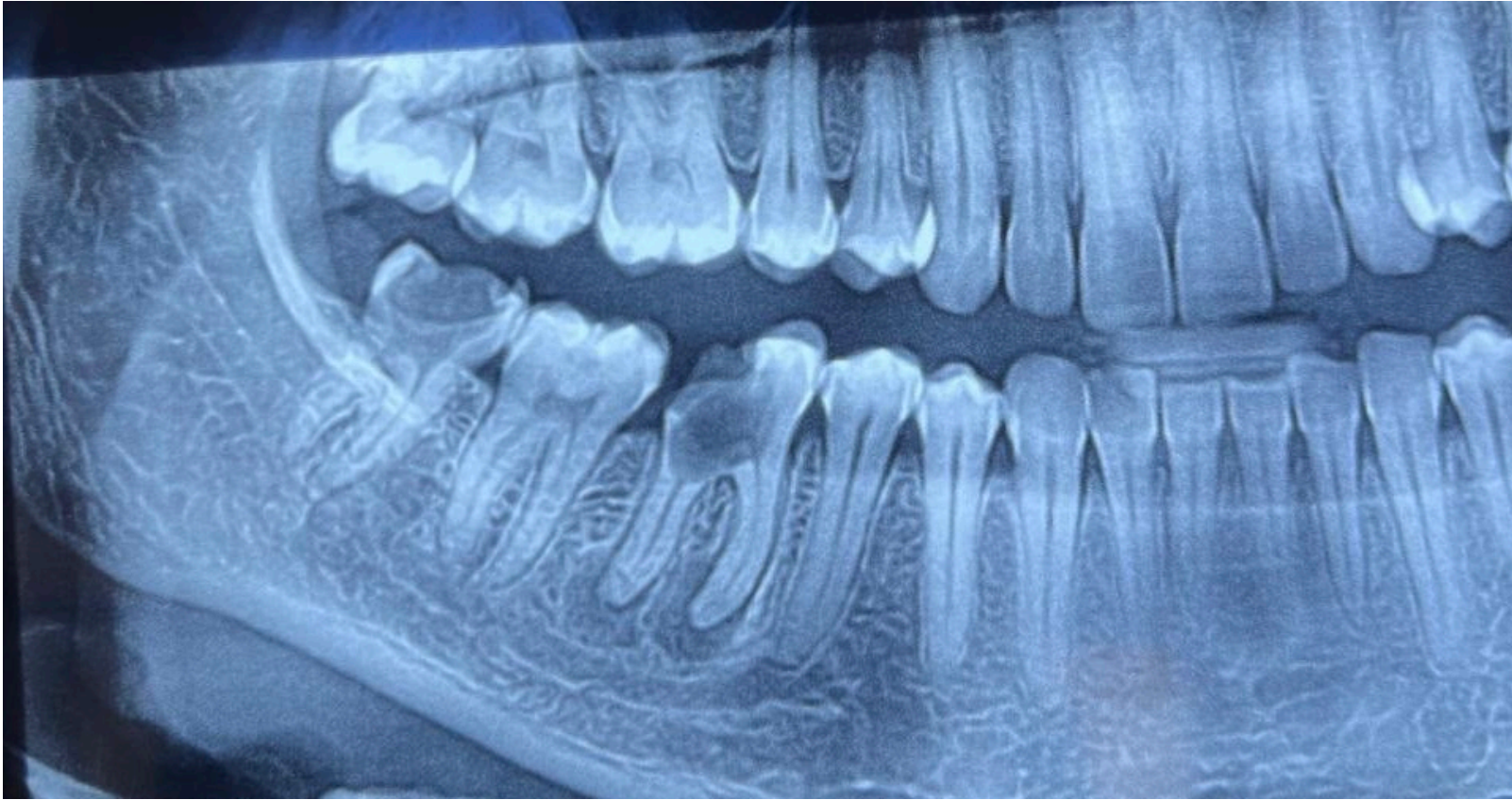

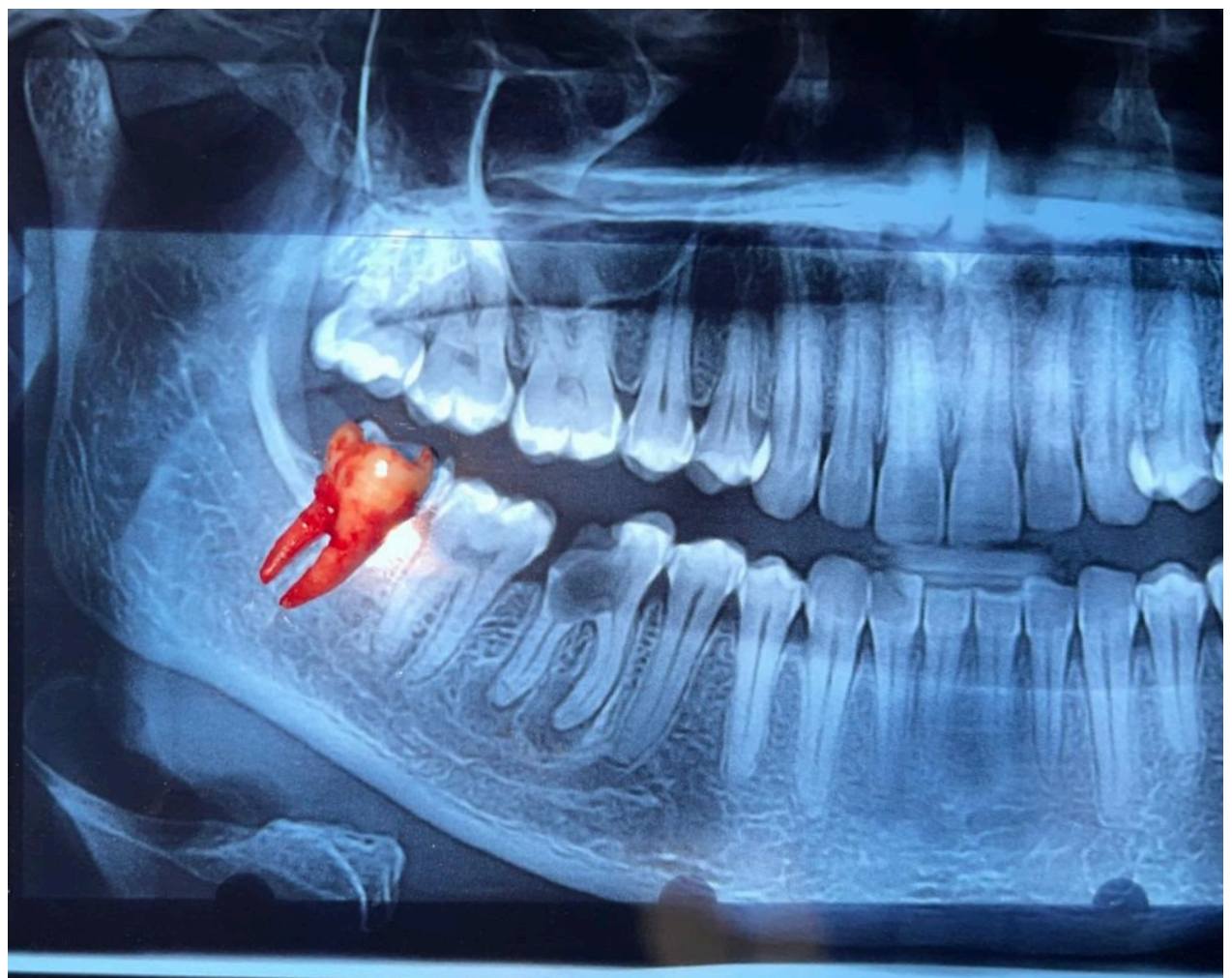

CASE-3

**OPD NO. 2Ju26-14744. Age-
30/F**

Patient reported to the department of oral and maxillofacial surgery in Luxmi bai institute of dental sciences and hospital with pain and swelling in the left lower back tooth region since 10-12 days.

ON CLINICAL EXAMINATION

Left lower 3rd molar was found to be carious which was then planned for surgical extraction.

ON RADIOGRAPHIC EXAMINATION

Roots were found to be curved and bulky and touching the upper border of inferior alveolar canal.



