

Luxmi Bai Institute of Dental Sciences and Hospital, Patiala

Department of Conservative Dentistry and Endodontics

OPD No.-2A26-18980

Age/Sex-39/F

Chief complaint-Patient complains of pain and swelling in the lower left back tooth region since 15 days.

Procedure-Non surgical endodontic retreatment done

Case-Endodontic retreatment



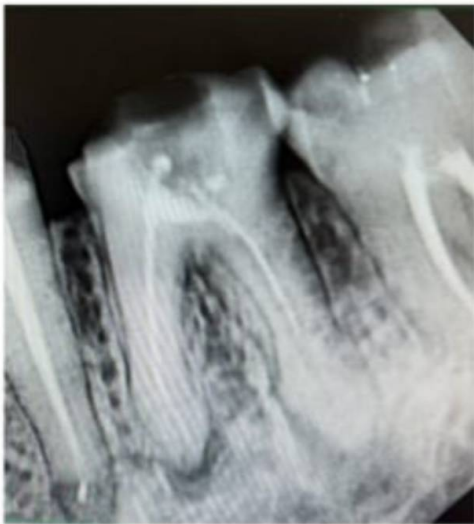

Pre op
w.r.t 36



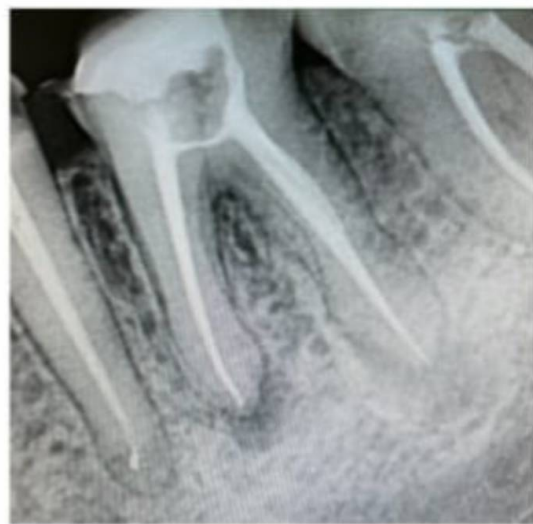

Post op
w.r.t 36

Luxmi bai institute of dental sciences and hospital, Patiala

Department of Conservative Dentistry and Endodontics

Opd No.-2A26-23091

Sex-M

Chief complaint-Patient reports with broken front teeth w.r.t upper front region

Procedure-Composite buildup was done w.r.t 11 and 21

Case-Composite build up



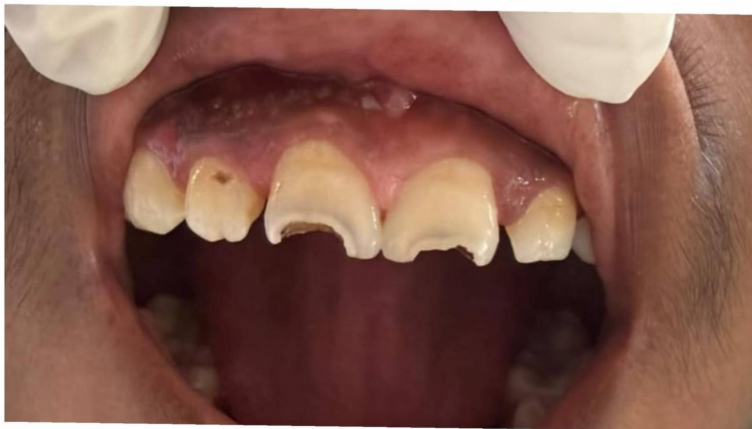

Pre op



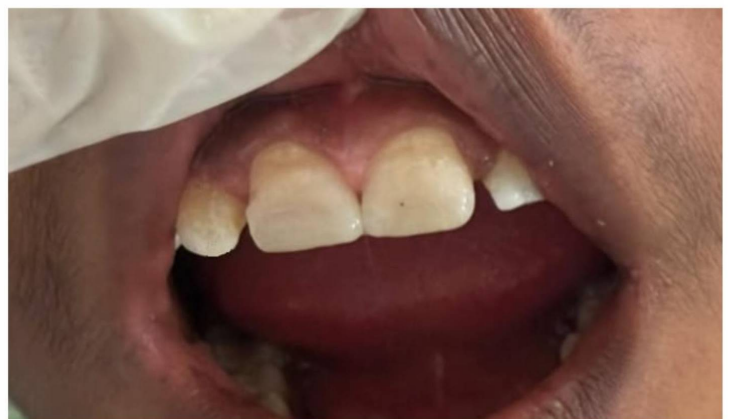

Post op

Luxmi Bai Institute of Dental Sciences and Hospital, Patiala

Department of Conservative Dentistry and Endodontics

OPD No.-2JU26-14574

Age/Sex-24/F

Chief complaint-Patient complains of pain in lower right back tooth region since 1 week

Procedure-Mandibular right second molar with a extremely rare root morphology presenting accessory mesial root containing a single canal, along with usual separate distal root with one canal, and mesial root containing ML and MB resulting in four canals.

Case-Rare Root Canal Configuration

